# New Gastrointestinal Diagnostic Modalities: Capsule Endoscopy

by **Thomas M. Attard** MD FAAP FACG Consultant Paediatrician, Gastroenterologist Mater Del Hospital

T

With an approximate length of 15 feet, the small intestine presents a daunting challenge to the clinician faced with symptoms referable to this relatively inaccessible area. In the last decade, capsule endoscopy (CE) has established an increasingly broad niche in the diagnostic armamentarium of both paediatric and adult clinicians; it is now the established standard of care in the work up of obscure gastrointestinal hemorrhage, suspected Crohn's Disease, polyposis syndromes and arguably, chronic abdominal pain.

CE usually involves an overnight fast. At the time of the investigation sensors (similar to ECG array) and a Holter-like receiver device are attached to the abdomen. The patient is asked to ingest a small pill-like device about the size of a vitamin pill (measuring 11mm x 26mm) (Figure 1) with a glass of water, and then can resume normal daily activities. After 8 hours the patient returns to the clinic to return the receiver device; the images are then downloaded on a standard PC for viewing. The pill passes naturally with a bowel movement, usually in less than 24 hours. Patients, including children, unable or unwilling to swallow the capsule can have it placed endoscopically; the procedure can be performed in adults and children weighting over 15 kgs.

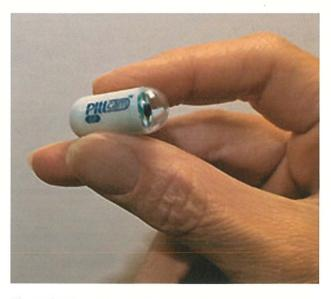

Figure 1: The miniature device used in capsule endoscopy

Capsule endoscopic findings include mucosal abnormalities including alterations in color, for example, erythema, surface contour including nodularity, erosions and ulcers, luminal contour abnormalities including extrinsic compression, intramural mass lesions, polyps, and strictures and stenoses (Figure 2). Coeliac disease may be associated with very characteristic scalloping of the intestinal mucosa in the duodenum and jejunum, although the standard of care to diagnose coeliac disease remains endoscopically-obtained biopsies showing villous blunting, crypt hyperplasia and intraepithelial lymphocytes.

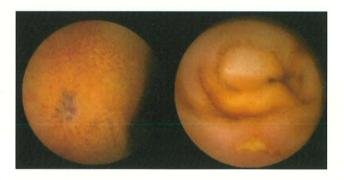

**Figure 2:** Venous malformation (L) and jejunal ulceration (R) on Capsule Endoscopy

### Indications for Capsule Endoscopy

CE may disclose a variety of small intestinal causes for gastrointestinal bleeding, including tumors, telangiectasia, ulcers and erosions including NSAID enteropathy. With recent advances in CE software that is available, including locally, images showing possible bleeding lesions are automatically identified, with further refinements rendering the detection of vascular pattern abnormalities easier.

Obscure gastrointestinal bleeding, defined as suspected chronic gastrointestinal hemorrhage in the context of negative upper endoscopy and colonoscopy, may be caused by a variety of lesions including small intestinal malignancy. CE is a safe, non-invasive, easily performed procedure that allows visualization of the entire small bowel. Two meta-analyses support the value of CE over push-enteroscopy in clinical practice, with an incremental yield of CE of 0.30.<sup>1,2</sup> In addition, both push and double balloon enteroscopy depend on operator experience and are more invasive. A strategy employing CE and endoscopic enteroscopy in tandem appears to give best diagnostic yield and risk-benefit ratio.3,4 Negative CE findings in obscure gastrointestinal hemorrhage are reassuring in that the incidence of rebleeding is exceedingly lower in negative compared to positive studies (5.6 cf 48% p=0.03).5 The International Conference on Capsule Endoscopy (ICCE) has published a widely supported management algorithm on obscure gastrointestinal hemorrhage (Figure 3).6



# New Gastrointestinal Diagnostic Modalities: Capsule Endoscopy

continued from page 4

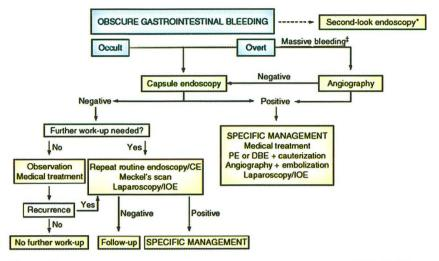

Figure 3: Proposed Management of Obscure GI Hemorrhage (ICCE 2005). Abbreviations: PE - push enteroscopy; DBE - double balloon enteroscopy; IOE - intra-operative enteroscopy

### Inflammatory Bowel Disease

Small intestinal involvement is the often elusive, defining pattern in Crohn's Disease. Given that there is no 'gold standard' in diagnosing small intestinal Crohn's Disease, CE appears to be more sensitive, especially for early and more proximal small intestinal mucosal lesions, than all other imaging modalities. This includes small bowel series, CT enterography and Magnetic Resonance Imaging.7 CE has consequently been shown to be useful in the investigation of indeterminate colitis with 29-40% of studied populations diagnosed with small intestinal lesions, therefore Crohn's, with important management sequelae.7, 8, 9, 10

### Small Bowel Tumors

CE has also rendered the diagnosis of small bowel tumors earlier with a corresponding better prognosis, still however critically dependent on the histologic subtype. Small Bowel tumors are diagnosed in 2.5 - 12% of investigations performed in adult patients. The most common indication in patients subsequently diagnosed with tumors is anemia or obscure gastrointestinal hemorrhage. Most tumors (60%) are malignant, including adenocarcinoma, carcinoid, melanoma and lymphoma. Benign lesions include gastrointestinal stromal tumors (GIST), hemangiomas and hamartomas.11

### Coeliac Disease

The diagnosis of Coeliac disease requires a combination of characteristic histologic abnormalities, and response to a gluten free diet. Capsule endoscopic abnormalities include duodeno-jejunal areas of fissuring, loss of villi and a scalloping mucosal pattern. CE is as accurate as histology in identifying severe spue,12, 13 and is useful in determining the extent of involvement14 and detection of associated small intestinal malignancy notably T-cell lymphoma and adenocarcinoma.

### Complications and Limitations of *Capsule Endoscopy* Problems with CE are rare, the

commonest being inability to ingest the capsule. Capsule retention or failure of complete passage through the intestine is exceedingly rare but cannot be predicted by prior normal small bowel series. The passage of a sham dissolvable capsule obviates both the patient's ability to swallow the capsule and the potential for retention of the same-sized device capsule. More commonly (15 - 20%) of cases in some series), slow gastric emptying or delayed small intestinal transit time may lead to incomplete small intestinal visualization. Measures including prokinetics and positioning appear to improve the diagnostic yield from CE.

The limitations of CE include the inability to biopsy abnormal areas and the potentially limited number of images of areas of interest which can be taken.

Although a steerable device is being studied, the ability to direct biopsies appears distant Centers of excellence have evolved programs including pushor double balloon enteroscopy to allow controlled visualization and biopsy of CE detected abnormalities.

In summary, CE appears to be a safe diagnostic modality that has an established niche in the investigation of diverse gastrointestinal disorders in children and adults; most notably obscure gastrointestinal bleeding, including unexplained anemia, suspected inflammatory bowel disease or indeterminate colitis. It is promising in the detection of small bowel tumors, polyps and coeliac disease.  $\leq$ 

#### References

1. Marmo R, Rotondano G, Piscopo R et al. Metaanalysis: capsule enteroscopy vs. conventional modalities in diagnosis of small bowel diseases. *Aliment Pharmacol Ther* 2005; 22(7):595-604. 2. Triester SL, Leighton JA, Leontiadis GI et al. A meta-analysis of the yield of capsule endoscopy compared to other diagnostic modalities in patients

compared to other diagnostic modalities in patients with obscure gastrointestinal bleeding. *Am J Gastroenterol* 2005; 100(11):2407-18. **3.** Gay G, Delvaux M, Fassler I. Outcome of capsule endoscopy in determining indication and route for push-and-pull endoscopy. *Endoscopy* 2006; 38(1):49-58.

4. Hadithi M, Heine GD, Jacobs MA et al. A 4. Hadini M, Hene GD, Jacobs MA *et al.* A prospective study comparing video capsule endoscopy with double-balloon enteroscopy in patients with obscure gastrointestinal bleeding. *Am J Gastro* 2006; 101:52-7.

5. Lai LH, Wong GL, Chow DK *et al.* Long-term follow-up of patients with obscure gastrintestinal after negative capsule endoscopy. *Am J Gastroenterol* 2006; 101(6):1224-8.

Pennazio M, Eisen G, Goldfarb N. ICCE consensus for obscure gastrointestinal bleeding. *Endoscopy* 2005; 37(10):1046-50.
 Triester SL, Leighton JA, Leontiadis GI *et al.* A

meta-analysis of the yield of capsule endoscopy compared to other diagnostic modalities in patients with non-stricturing small bowel Crohn's disease. *Am J Gastroenterol* 2006; 101(5):954-64.
8. Mow WS, Lo SK, Targan SR *et al.* Initial experience with wireless capsule enteroscopy in the

diagnosis and management of inflammatory bowel disease. *Clin Gastroenterol Hepatol* 2004; 2(1):31-40.

9. Valle J, Alcántara M, Pérez-Grueso MJ et al. Clinical features of patients with negative results from traditional diagnostic work-up and Crohn's disease findings from capsule endoscopy. J Clin Gastroenterol 2006; 40(8):692-6.

10. Leighton JA, Legnani P, Seidman EG. Role of capsule endoscopy in inflammatory bowel disease: where we are and where we are going. *Inflamm Bowel Dis* 2007, 13(3):331-7.
11. Cobrin GM, Pittman RH, Lewis BS. Increased

Cobrin Givi, Pittman RF, Lewis BS. Increased diagnostic yield of small bowel tumours with capsule endoscopy. *Cancer* 2006; 107(1):22-7.
 Cellier C, P. Green HR, Collin P *et al.* ICCE Consensus for Celiac Disease *Endoscopy* 2005;

37:1055-9

13. Green PH, Murray JA. Routine duodenal biopsies to exclude celiac disease? *Gastrointest Endosc* 2003;

Melmed GY, Lo SK. Capsule endoscopy: practical applications. *Clin Gastroenterol Hepatol* 2005; 3(5):411-22.