Hutter D, Kreiter B, Riedel T, Wagner B, Kadner A, Pfammatter JP.Free left ventricular wall rupter in a newborn. Images Paediatr Cardiol 2015;17(4):1-3.



Hutter D¹, Kreiter B², Riedel T², Wagner B², Kadner A¹, Pfammatter JP¹. Free left ventricular wall rupter in a newborn. Images Paediatr Cardiol 2015;17(4):1-3.

¹ Center of Congenital Heart Disease, Departments of Cardiology and Cardiac Surgery, University Hospital of Bern, Switzerland.

² Division of Pediatric Intensive Care Unit, Department of Pediatrics, University Children's Hospital of Bern, Switzerland.

Free left ventricular wall rupture is very rare but mostly fatal complication of acute myocardial infarction in the elderly.^{1,2}. Without the presence of congenital heart disease, preceding cardiac surgery or an isolated ventricular diverticulum, spontaneous rupture of the free left ventricular wall in neonates has not been described to date.^{3,4} We present a newborn baby who was brought to the Pediatric Intensive Care Unit (PICU) of the University Children's Hospital in Bern, Switzerland in hemodynamic shock. Clinical assessment revealed bi-ocular cataract and a severe form of hypertrophic obstructive cardiomyopathy, both highly suspicious findings for an underlying mitochondrial myopathy.^{5,6} The newborn underwent extensive metabolic and genetic screening and was discharged from the PICU to the regular ward.

Three days after discharge to the ward an acute deterioration with cardiorespiratory failure required immediate intubation and ventilation. Subsequent to successful resuscitation the patient's condition quickly stabilized. The event was interpreted as severe metabolic crisis. Two days later, the chest X-ray revealed a significantly enlarged heart silhouette with mild pulmonary edema (Fig. 1).

Figure 1: Chest x-ray with a significantly enlarged heart silhouette, mild bilateral pulmonary oedema formation and right upper lobe atelectasis with an endotracheal tube placed within the right main bronchus.

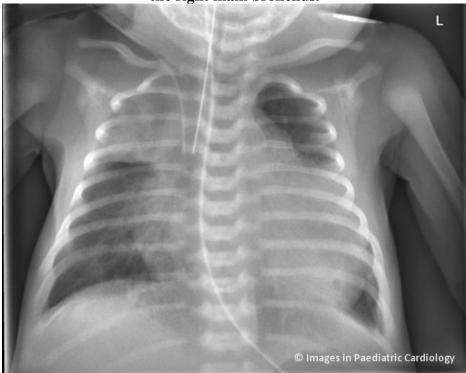

Echocardiography was performed to rule out progressive heart failure. A circular pericardial tamponade was found, originating from a slit-like rupture of left ventricle at the apex (Fig. 2-4).

Figure 2: Circular pericardial tamponade with apical slit within the left ventricle. Aneurysm like deformed pericardium in face of intermittent systolic left ventricular pressure conditions.

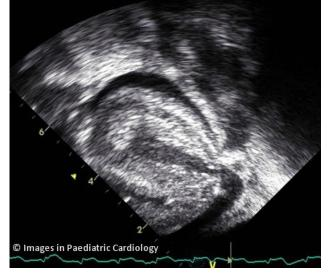

Figure 3: Slightly different view of the slit like ruptured apex of the left ventricle.

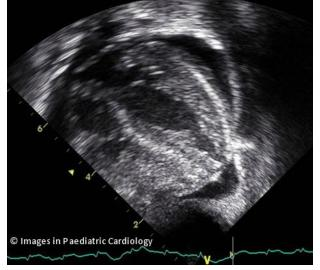

Figure 4: Colour Doppler signal along the myocardial defect demonstrating the connection betwee<u>n the intraventricular cavity and the pericardial</u> space.

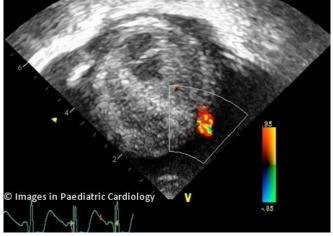

Hutter D, Kreiter B, Riedel T, Wagner B, Kadner A, Pfammatter JP.Free left ventricular wall rupter in a newborn. Images Paediatr Cardiol 2015;17(4):1-3.

We speculate that the rupture of the left ventricle occurred due to myocardial ischemia at the time when the baby acutely deteriorated on the ward. Positive pressure ventilation in presence of a stiff, hypertrophied left ventricle was most likely able to reduce the hemodynamic impact of the pericardial effusion by initially maintaining a pressure balance between pericardial space and heart cavities.

Due to the poor prognosis of the underlying metabolic disorder, cardiac surgery was not offered to the patient. The baby survived another fourteen days without further escalation of medical therapy. The increasing hemodynamic impact of pericardial effusion together with the worsening diastolic dysfunction in the face of a massive hypertrophic metabolic cardiomyopathy eventually led to fatal cardiorespiratory failure.

References

- 1. Keeley EC, de Lemos JA. Free wall rupture in the elderly: deleterious effect of fibrinolytic therapy on the ageing heart. Eur Heart J. 2005;26:1693-4.
- 2. Reardon MJ, Carr CL, Diamond A, Letsou GV, Safi HJ, Espada R, Baldwin JC. Ischemic left ventricular free wall rupture: prediction, diagnosis, and treatment. Ann Thorac Surg. 1997;64:1509-13.
- 3. Gil-Jaurena JM, Aroca Á, Pérez-Caballero R, Pita A. Free wall rupture after arterial switch operation. Ann Thorac Surg. 2014;98:2230-1.
- 4. Westaby S, Katsumata T, Runciman M, Burch M. Ruptured left ventricular diverticulum in infancy. Ann Thorac Surg. 1997;64:1181-2.
- Morava E, Sengers R, Ter Laak H, Van Den Heuvel L, Janssen A, Trijbels F, Cruysberg H, Boelen C, Smeitink J. Congenital hypertrophic cardiomyopathy, cataract, mitochondrial myopathy and defective oxidative phosphorylation in two siblings with Sengers-like syndrome. Eur J Pediatr. 2004;163:467-71.
- 6. Sengers RC, Stadhouders AM, van Lakwijk-Vondrovicova E, Kubat K, Ruitenbeek W. Hypertrophic cardiomyopathy associated with a mitochondrial myopathy of voluntary muscles and congenital cataract. Br Heart J. 1985;54:543-7.

Contact Information

Damian Hutter, Division of Pediatric Cardiology, University Hospital of Bern, 3010 Bern, Switzerland, Tel. +41-31-632-89-24, Fax. +41-31-632-80-50, Email: damian.hutter@insel.ch



© Images in Paediatric Cardiology (1999-2015)