

Histopathological characterization of the oral lichenoid disease subtypes and the relation with the clinical data

Javier Alberdi-Navarro ¹, Xabier Marichalar-Mendia ¹, María-José Lartitegui-Sebastián ¹, María-Luisa Gainza-Cirauqui ², María-Ángeles Echebarria-Goikouria ¹, José-Manuel Aguirre-Urizar ¹

¹ Oral Medicine and Oral and Maxillofacial Pathology Units, Dental Clinic Service. Department of Stomatology II. UFI 11/25. University of the Basque Country/ EHU

² Department of Dental Surgery, Faculty of Dental Surgery, University of Malta

Correspondence:

Unidad de Patología Oral y Maxilofacial
Servicio Clínica Odontológica
Facultad de Medicina y Enfermería
Universidad del País Vasco/
EHU Leioa 48940. Vizcaya
España, Spain
alberdinavarrojavier@gmail.com

Alberdi-Navarro J, Marichalar-Mendia X, Lartitegui-Sebastián MJ, Gainza-Cirauqui ML, Echebarria-Goikouria MA, Aguirre-Urizar JM. Histopathological characterization of the oral lichenoid disease subtypes and the relation with the clinical data. Med Oral Patol Oral Cir Bucal. 2017 May 1;22 (3):e307-13.
<http://www.medicinaoral.com/medoralfree01/v22i3/medoralv22i3p307.pdf>

Received: 15/11/2016

Accepted: 15/02/2017

Article Number: 21730 <http://www.medicinaoral.com/>
© Medicina Oral S. L. C.I.F. B 96689336 - pISSN 1698-4447 - eISSN: 1698-6946
eMail: medicina@medicinaoral.com
Indexed in:
Science Citation Index Expanded
Journal Citation Reports
Index Medicus, MEDLINE, PubMed
Scopus, Embase and Emcare
Indice Médico Español

Abstract

Background: The aim of the study was to analyze the histopathological characteristics of samples with a diagnosis of oral lichenoid disease (OLD) and their link with the location and the type of clinical lesion, and the clinico-pathological subtypes.

Material and Methods: Retrospective study on 85 consecutive patients diagnosed with OLD (58 women and 27 men, mean age of 57.7 years). Clinical and histopathological characterization of each case (modified WHO criteria). Collection of the clinical and histopathological data of the lesions. Descriptive and comparative statistical analysis of the results.

Results: The 78.8% of the cases were considered clinically typical while the 21.2% were considered compatible. Histologically, 52.9% were classified as typical and 47.1% as compatible. Biopsies from “plaque-like” lesions presented hyperkeratosis ($p<0.001$) and epithelial dysplasia ($p=0.06$) more frequently. Furthermore, acute inflammation was more evident in erosive-ulcerative lesions ($p=0.001$). Differences regarding the location of the biopsy were statistically non-significant. However, 42.9% of the tongue biopsies showed epithelial dysplasia.

Conclusions: The histopathological aspect of this disorder is not specific and does not allow us to differentiate between the main subtypes. Therefore, the main reasons to perform a biopsy in this disorder are to define the differential diagnosis and to rule out epithelial dysplasia or a carcinoma. The final histopathological result may be subject to the type of lesion that is biopsied.

Key words: Oral lichenoid disease, histopathology, subtypes, characterization, oral lichen planus, oral lichenoid lesion, epithelial dysplasia.

Introduction

The term oral lichenoid disease (OLD) encompasses a group of pathological processes with an immunological base, generically called “oral lichen planus”, and that present characteristically with white papules on the oral mucosa (1). The etiology of this disease is unknown in most cases and is considered an oral potentially malignant disorder, with major controversies on its classification, its clinical and histological diagnosis, and its prognosis (1-6).

Based on previous studies (2,7) that showed important prognostic implications, we consider that there are two main OLD subtypes: oral lichen planus (OLP) and oral lichenoid lesions (OLL) (1,7-9).

Typically, the clinical and histopathological assessments are required in all cases in order to perform a proper diagnosis of these disorders (6,8,9). An adequate clinical and histopathological analysis is crucial to reach a diagnosis and to assess the malignant potential of each case (2,6).

Most studies (2,7,10,11) agree, that the application of the WHO diagnostic criteria, modified by van der Meij and van der Waal in 2003 (8) for lichenoid processes, has proven to be inefficient in establishing a good correlation between the clinical and histopathological diagnosis, and to differentiate between oral lichen planus (OLP) and oral lichenoid lesions (OLL). Nonetheless, the study by Rad *et al.* in 2009 (12), showed a good correlation between the clinical and the histopathological aspects.

Classically, several histopathological data have been considered as the differentiating characteristics between lichen planus and lichenoid lesions, such as a deeper inflammatory infiltrate, perivascular inflammation, inflammatory cells such as polymorphonuclear neutrophils, etc. (6,13,14). Moreover, the presence of epithelial dysplasia is a controversial datum in the histopathological analysis of these biopsies and, for some authors (6,8), it may even invalidate the diagnosis of oral lichen planus.

The lack of clear histopathological criteria that allow us to differentiate the main subtypes has motivated some to question the need to perform a diagnostic biopsy on this disorder (15). For these authors (15), the diagnostic biopsy would not be strictly necessary, although performing it would be a cautious measure in order to assess the presence or absence of epithelial dysplasia (16). Other authors support this premise (5,16,17).

The relationship between the histopathological aspect of this disorder and some clinical parameters, such as the location of the lesions and the type of clinical lesion biopsied, has been sparsely studied (18,19). Recently, however, these clinical parameters have been suggested as possible modifying factors of the histopathological aspects (6).

Based on this data, we designed this study to determine the histopathological characteristics of the biopsies of this disorder and its main subtypes, and to determine the relation with the clinical data of location and type of lesion biopsied.

Material and Methods

We performed a retrospective study on 85 patients clinically diagnosed with OLD and who had a diagnostic biopsy from the oral mucosa involved. The study was performed in the Oral Medicine and Oral and Maxillofacial Pathology Units of the Dental Clinic Service of the University of the Basque Country/ EHU.

The group of patients comprised 58 (68.2%) women and 27 (31.8%) men, with a mean age of 57.7 years at the time when the biopsy was taken (range 34-91).

This study was approved by the Ethics, Investigation and Teaching Committee (CEISH) of the University of the Basque Country/ EHU (CEISH185/2012).

A specific clinicopathological diagnostic protocol was compiled for all cases following the criteria established by van der Meij and van der Waal (8) and Cortés *et al.* (9). Based on these criteria, patients and biopsies were classified as follows: Clinically Typical (CT), Clinically Compatible (CC), Histopathologically Typical (HT) and Histopathologically Compatible (HC).

To consider a case as CT, the patient had to comply with the following conditions: 1. Presence of bilateral and roughly symmetrical lesions, 2. Presence of white-grey papules in a reticular pattern, 3. Presence, occasionally, of erosive-ulcerative, vesicular and/or plaque-like lesions. When any of these characteristics was absent, it was considered a CC case (8,9).

Regarding the histopathological features, a case was considered HT when the following characteristics were fulfilled: 1. Presence of a “band-like” chronic inflammatory infiltrate (mainly lymphocytic), 2. Presence of hydropic degeneration of the basal layer, and 3. Absence of dysplasia. When any of these characteristics was absent, the case was considered as HC (8,9).

Three specialists in Oral Pathology performed the histopathological assessment on H&E samples by gathering and assessing the main histopathological characteristics that differentiate between oral lichen planus and oral lichenoid lesions (13,14). Agreement was reached on the results with a Kappa index of 0.84.

A descriptive and comparative statistical analysis was performed with the data obtained (Chi-square test). Results were considered statistically significant when $p \leq 0.05$.

Results

Following the criteria established by van der Meij and van der Waal in 2003 (8) and Cortés *et al.* in 2009 (9), 67 (78.8%) of the patients were classified as Clinically

Typical and 18 (21.2%) as Clinically Compatible. Histopathologically, 40 (47.1%) of the biopsies from our patients were classified as Histopathologically Typical and 45 (52.9%) as Histopathologically Compatible. Table 1 shows the key data of these groups.

The histopathological characteristics of the biopsies in relation to the clinical subtypes are shown in table 2. Differences in all the studied data were non-significant.

Table 2 shows the histopathological characteristics of the biopsies in relation to the histopathological subtypes (Fig. 1). A statistically significant higher number of Civatte bodies was observed in the HT group ($p=0.025$).

Regarding the location of the biopsy, 62 (72%) cases had a biopsy of the buccal mucosa, making it the most fre-

quently biopsied, followed by the gingiva in 13 (15.3%) cases, the tongue in 7 (8.2%), the palate in 2 (2.3%) and the floor of the mouth in 1 (1.2%) case. The last two locations were grouped as “others”. Non-significant differences were observed between the different locations and the histopathological aspects. Nonetheless, the 42.9% of the biopsies performed in tongue showed epithelial dysplasia ($p=0.089$) (Table 3).

When considering the type of lesion biopsied, the most frequent presentation were the papules in 55 (64.7%) cases, followed by the erosive-ulcerative lesions in 17 (20%) cases and the plaque lesions in 13 (15.3%) cases. We recognized a higher frequency of hyperkeratosis ($p=0.001$) and epithelial dysplasia ($p=0.006$) in

Table 1: Clinical and histopathological classification of the sample according to the subtype (van der Meij and van der Waal 2003; Cortés et al. 2009) (8,9).

	Total	CT	CC	HT	HC
N (%)	85 (100%)	67 (78.8%)	18 (21.2%)	40 (47.1%)	45 (52.9%)
Gender Female/male	58/27	47/20	11/7	26/14	32/13
Mean age (range) years	57.7 (34-91)	58.4 (38-91)	54.6 (34-83)	55.8 (34-91)	58.9 (41-88)

CT: Clinically typical; CC: Clinically compatible; HT: Histologically typical; HC: Histologically compatible.

Table 2: Main histopathological characteristics of the clinical and histological subtypes of OLD.

Datum	CT n= 67	CC n= 18	<i>p</i>	HT n= 40	HC n= 45	<i>p</i>
Hyperparakeratosis	16 (23.9%)	4 (22.2%)	>0.05	8 (20%)	12 (26.7%)	0.47
Orthokeratosis	16 (23.9%)	4 (22.2%)	>0.05	8 (20%)	12 (26.7%)	0.47
Hyperorthokeratosis	26 (38.8%)	8 (44.4%)	0.665	14 (35%)	20 (44.4%)	0.375
Epithelial atrophy	39 (58.2%)	8 (44.4%)	0.297	23 (57.5%)	24 (53.3%)	0.7
Civatte bodies	29 (43.3%)	11 (61.1%)	0.179	24 (60%)	16 (35.6%)	0.025
“Band-like” inflammatory infiltrate	63 (94%)	16 (88.9%)	0.603	40 (100%)	39 (86.7%)	0.024
Hydropic degeneration of the basal layer	36 (53.7%)	9 (50%)	0.778	40 (100%)	5 (11.1%)	<0.001
Deep inflammatory infiltrate	6 (9%)	4 (22.2%)	0.208	5 (12.5%)	5 (11.1%)	>0.05
Perivascular inflammation	7 (10.4%)	2 (11.1%)	>0.05	3 (7.5%)	6 (13.3%)	0.491
Pseudofollicular inflammatory pattern	2 (3%)	0 (0%)	>0.05	1 (2.5%)	1 (2.2%)	>0.05
Polymorphonuclear inflammatory infiltrate	4 (6%)	0 (0%)	0.574	1 (2.5%)	3 (6.7%)	0.61
No Epithelial Dysplasia	61 (91%)	16 (88.9%)	0.936	40 (100%)	37 (82.2%)	0.004
Mild Epithelial Dysplasia	4 (6%)	2 (11.1%)		0 (0%)	6 (13.3%)	
Moderate Epithelial Dysplasia	2 (3%)	0 (0%)		0 (0%)	2 (4.4%)	
Severe Epithelial Dysplasia	0 (0%)	0 (0%)		0 (0%)	0 (0%)	

CT: Clinically Typical; CC: Clinically Compatible; HT: Histologically Typical; HC: Histologically Compatible.

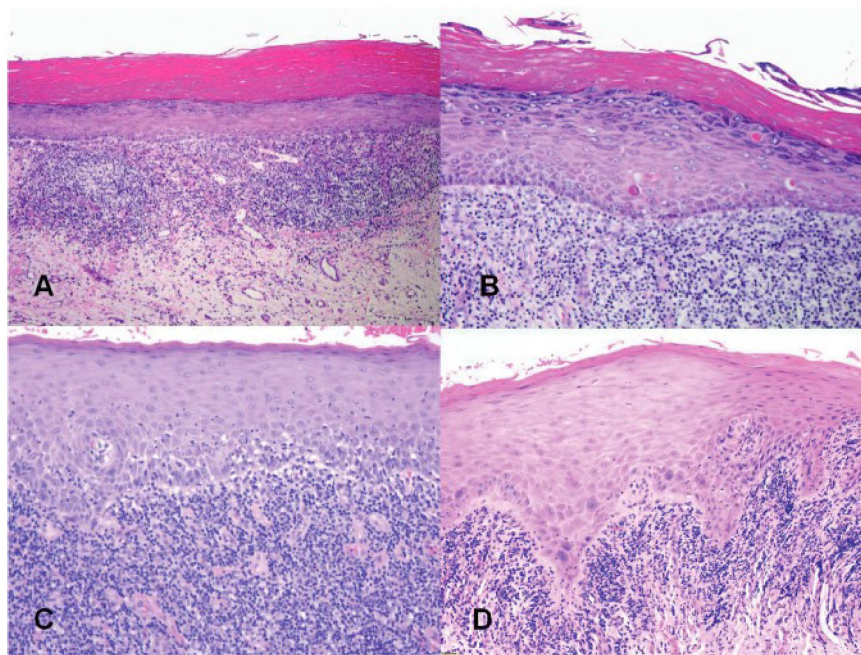

Fig. 1: Histopathological data from the Oral Lichenoid Disease (OLD) biopsies. A) Hyperorthokeratosis, flattening of the ridges and “band-like” chronic lymphocytic inflammatory infiltrate. H&E 20x. B) Hyperorthokeratosis with granulosis, Civatte bodies and chorionic inflammatory infiltrate. H&E 40x. C) Basal layer degeneration, lymphocytic inflammatory infiltrate and vascular proliferation. H&E 40x. D) Mild dysplastic changes and chronic lymphocytic inflammatory infiltrate. H&E 40x.

Table 3: Histopathological characteristics of the OLD biopsies in relation to the location of the biopsied lesion.

Datum	Buccal mucosa n= 62	Gingiva n= 13	Tongue n= 7	Others n=3	<i>p</i>
Histologically Typical	32 (51.6%)	4 (30.8%)	3 (42.9%)	1 (33.3%)	0.527
Histologically Compatible	30 (48.4%)	9 (69.2%)	4 (57.1%)	2 (66.7%)	
Hyperparakeratosis	18 (29%)	1 (7.7%)	1 (14.3%)	0 (0%)	0.154
Orthokeratosis	17 (27.3%)	2 (15.4%)	0 (0%)	1 (33.3%)	0.177
Hyperorthokeratosis	20 (32.3%)	9 (69.2%)	4 (57.1%)	1 (33.3%)	0.071
Epithelial atrophy	32 (51.6%)	9 (69.2%)	4 (57.1%)	2 (66.7%)	0.667
Civatte bodies	29 (47.8%)	4 (30.8%)	4 (57.1%)	3 (100%)	0.101
“Band-like” inflammatory infiltrate	60 (96.8%)	10 (76.9%)	6 (85.7%)	3 (100%)	0.116
Hydropic degeneration of the basal layer	34 (54.8%)	4 (30.8%)	5 (71.4%)	1 (33.3%)	0.223
Deep inflammatory infiltrate	12 (19.4%)	1 (7.7%)	0 (0%)	1 (33.3%)	0.388
Perivascular inflammation	7 (11.3%)	1 (7.7%)	0 (0%)	1 (33.3%)	0.416
Pseudofollicular inflammatory pattern	2 (3.2%)	0 (0%)	0 (0%)	0 (0%)	0.734
Polymorphonuclear inflammatory infiltrate	2 (3.2%)	0 (0%)	2 (28.6%)	0 (0%)	0.102
No Epithelial Dysplasia	57 (91.9%)	13 (100%)	4 (54.1%)	3 (100%)	0.089
Mild Epithelial Dysplasia	3 (4.8%)	0 (0%)	3 (42.9%)	0 (0%)	
Moderate Epithelial Dysplasia	2 (3.2%)	0 (0%)	0 (0%)	0 (0%)	
Severe Epithelial Dysplasia	0 (0%)	0 (0%)	0 (0%)	0 (0%)	

the plaque lesions. Furthermore, we observed greater presence of acute inflammatory infiltrate in cases of erosive-ulcerative lesions ($p=0,001$). Although the differences were non-significant, we recognized a higher prevalence of deep inflammatory infiltrate in non-papular lesions ($p=0.058$) (Table 4).

Discussion

“Oral lichenoid disease” continues to be a controversial oral potentially malignant disorder that encompasses

not be used as infallible and specific diagnostic criteria. A reasonable explanation would be considering the natural course of this pathology, chronic and dynamic; therefore, the histopathological aspect may vary, depending on the biological moment in which this biopsy is performed (6,20,21). Another key aspect would be related to the location and the type of lesion of the biopsy (6). Few studies (18,19) have evaluated the clinical aspect in relation to the histopathological characteristics of the biopsies in these patients.

Table 4: Histopathological characteristics in relation to the type of lesion biopsied.

Datum	Papules n=55	Erosion/ Ulceration n=17	Plaque n=13	p
Histologically Typical	28 (50.9%)	9 (52.9%)	3 (23.1%)	0.168
Histologically Compatible	27 (49.1%)	8 (47.1%)	10 (76.9%)	
Hyperparakeratosis	15 (27.3%)	3 (17.6%)	2 (15.4%)	0.525
Orthokeratosis	16 (29.1%)	3 (17.6%)	1 (7.7%)	0.171
Hyperorthokeratosis	19 (34.5%)	3 (17.6%)	12 (92.3%)	<0.001
Epithelial atrophy	29 (52.7%)	10 (58.8%)	8 (61.5%)	0.803
Civatte bodies	27 (49.1%)	7 (41.2%)	6 (46.2%)	0.847
“Band-like” inflammatory infiltrate	52 (94.5%)	16 (94.1%)	11 (84.6%)	0.516
Hydropic degeneration of the basal layer	29 (52.7%)	10 (58.8%)	6 (46.2%)	0.788
Deep inflammatory infiltrate	3 (5.5%)	4 (23.5%)	3 (23.1%)	0.058
Perivascular infiltrate	4 (7.3%)	3 (17.6%)	2 (15.4%)	0.416
Pseudofollicular inflammatory pattern	2 (3.6%)	0 (0%)	0 (0%)	0.413
Polymorphonuclear inflammatory infiltrate	0 (0%)	4 (23.5%)	0 (0%)	0.001
No Epithelial Dysplasia	54 (98.2%)	14 (82.4%)	9 (69.2%)	0.006
Mild Epithelial Dysplasia	1 (1.8%)	3 (17.6%)	2 (15.4%)	
Moderate Epithelial Dysplasia	0 (0%)	0 (0%)	2 (15.4%)	
Severe Epithelial Dysplasia	0 (0%)	0 (0%)	0 (0%)	

different processes of an immunological base presenting clinically as white papules in the oral mucosa (1). Performing an adequate diagnosis is essential to determine the true ability of a malignant transformation, considered to be different depending if it is a typical case (OLP) or a compatible case (OLL) (2,7).

Our results confirm that there is no relation between the different clinical and histopathological subtypes of this disease, as has been presented in other studies (2,7,10,11). Therefore, we consider that the histopathological characteristics observed in the biopsies of this disorder should

Karatsaidis *et al.* (18), compared the epithelial thickness in papular and erythematous lesions showing a greater thinning of the epithelium in the later, as would have been expected. Furthermore, Fernández-González *et al.* (19) assessed histopathological aspects in relation to clinical aspects. They document a greater keratinization in biopsies from reticulo-papular lesions and the presence of polymorphonuclear neutrophils in biopsies from atrophic-erosive lesions.

In our study, the histopathology showed non-significant differences in relation to the location of the lesion from

where the biopsy was taken. We did, however, recognize a greater presence of hyperorthokeratosis in biopsies taken from the gingiva and the tongue that we believe may be due to a physiological factor as these locations are formed by masticatory mucosa, which would have a greater tendency to form orthokeratosis.

A result to highlight from our study is that we observed epithelial dysplasia in 42.9% of the biopsies performed on the tongue although, in most cases, it was mild. Taking this finding into account, as well as considering that one of the aims of the histopathological study in patients with this disorder is to rule out epithelial dysplasia (15), and that the tongue is the most common location for oral squamous cell carcinoma (22), we believe that this should be the location of choice when performing a biopsy in this disorder.

The presence of epithelial dysplasia is an important and controversial aspect in the histopathological analysis of these biopsies. In the recent years, several articles have referred to epithelial dysplasia as a clinical process by using the term “oral dysplasia” (6,23). We consider this as a misconception since epithelial dysplasia is a histopathological concept that is characterized by a group of architectural and cytological morphological alterations and not a clinical condition (24).

Furthermore, as other authors have stated (18), our group considers that the term “lichenoid dysplasia” devised by Krutchkoff and Eisenberg in 1985 (25) is inappropriate, since it can lead to confusion and can be misinterpreted by the clinician or by the surgeon. The chronic inflammatory infiltrate associated to lesions with epithelial dysplasia is an immunological activation phenomenon associated with a carcinogenic event and its origin is different from the origin of the infiltrate observed in oral lichenoid disease (26,27).

One of the main characteristics of this disorder is the presence of a “band-like” parabasal chronic inflammatory infiltrate that, together with the hydropic degeneration of the basal layer, defines the “interphase or lichenoid mucositis” (5).

The polymorphonuclear infiltrate observed in these biopsies, has been typically linked with the OLL cases (14). Nevertheless, our results show that the type of lesion biopsied conditions this infiltrate in great measure, as pointed out by Fernández-González *et al.* (19). In our case, this polymorphonuclear inflammatory infiltrate was observed only in erosive-ulcerative lesions. Furthermore, the study by Thornhill *et al.* (14) failed to consider the type of lesion that was biopsied.

In recent years, controversy on the existence and relevance of plaque-like lesions in patients with OLD has emerged, even pointing out that it may anticipate a proliferative verrucous leukoplakia (PVL) (28-30). In relation to this, we should mention that, in our study, epithelial dysplasia was more significant in biopsies

from plaque-like lesions. This result would support the importance of always performing a biopsy when these lesions are present in OLD patients.

Finally, in relation to the subtypes in this disorder (typical/compatible), the only significant histopathological difference observed was on the higher number of Civatte bodies present in the histopathologically typical cases. This finding probably reflects a greater presence of hydropic degeneration of the basal layer of the epithelium associated with an evident lymphocytic inflammatory infiltrate in the chorion, all of which characterize the histopathologically typical cases.

With our findings, we consider that we are incapable of differentiating between the subtypes of OLD with the histopathological data. Therefore, we believe that the main aims in performing a biopsy in this disorder should be to differentiate it from other specific pathologies of the oral mucosa and to rule out the epithelial dysplasia or an oral squamous cell carcinoma.

We believe that, when performing a biopsy, the location and type of clinical lesion are very important aspects to assess as it can modify, in great measure, the histopathological aspects.

As a practical conclusion from our study, we consider that, when possible, a biopsy of the lesions of the tongue and of the plaque-like lesions should be performed since these have shown a higher percentage of epithelial dysplasia and, therefore, would have a higher risk of malignant transformation in this oral premalignant disorder.

References

1. Aguirre-Urizar JM. Letter to Editor: oral lichenoid disease. A new classification proposal. *Med Oral Patol Oral Cir Bucal.* 2008;13:E224.
2. van der Meij EH, Mast H, van der Waal I. The possible premalignant character of oral lichen planus and oral lichenoid lesions: a prospective five-year follow-up study of 192 patients. *Oral Oncol.* 2007;43:742-8.
3. González-Moles MA, Scully C, Gil-Montoya JA. Oral lichen planus: controversies surrounding malignant transformation. *Oral Dis.* 2008;14:229-43.
4. Fitzpatrick SG, Hirsch SA, Gordon SC. The malignant transformation of oral lichen planus and oral lichenoid lesions: a systematic review. *J Am Dent Assoc.* 2014;145:45-56.
5. Khudhur AS, Di Zenzo G, Carrozzo M. Oral lichenoid tissue reactions: diagnosis and classification. *Expert Rev Mol Diagn.* 2014;14:169-84.
6. Cheng YS, Gould A, Kurago Z, Fantasia J, Muller S. Diagnosis of oral lichen planus: a position paper of the American Academy of Oral and Maxillofacial Pathology. *Oral Surg Oral Med Oral Pathol Oral Radiol.* 2016;122:332-54.
7. van der Meij EH, Schepman KP, van der Waal I. The possible premalignant character of oral lichen planus and oral lichenoid lesions: a prospective study. *Oral Surg Oral Med Oral Pathol Oral Radiol Endod.* 2003;96:164-71.
8. van der Meij EH, van der Waal I. Lack of clinicopathologic correlation in the diagnosis of oral lichen planus based on the presently available diagnostic criteria and suggestions for modifications. *J Oral Pathol Med.* 2003;32:502-12.
9. Cortés-Ramírez DA, Gainza-Cirauqui ML, Echebarria-Goikouria MA, Aguirre-Urizar JM. Oral lichenoid disease as a premalignant

- condition: the controversies and the unknown. *Med Oral Patol Oral Cir Bucal*. 2009;14:E118-22.
10. Mravak-Stipetić M, Lončar-Brzak B, Bakale-Hodak I, Sabol I, Seiwerth S, Majstorović M, et al. Clinicopathologic correlation of oral lichen planus and oral lichenoid lesions: a preliminary study. *ScientificWorldJournal*. 2014;2014:746874.
 11. Hiremath S, Kale AD, Hallikerimath S. Clinico-pathological study to evaluate oral lichen planus form the establishment of clinical and histopathological diagnostic criteria. *Turk Patoloji Derg*. 2015;31:24-9.
 12. Rad M, Hashemipour MA, Mojtahedi A, Zarei MR, Chamani G, Kakoei S, et al. Correlation between clinical and histopathologic diagnoses of oral lichen planus based on modified WHO diagnostic criteria. *Oral Surg Oral Med Oral Pathol Oral Radiol Endod*. 2009;107:796-800.
 13. Ismail SB, Kumar SK, Zain RB. Oral lichen planus and lichenoid reactions: etiopathogenesis, diagnosis, management and malignant transformation. *J Oral Sci*. 2007;49:89-106.
 14. Thornhill MH, Sankar V, Xu XJ, Barrett AW, High AS, Odell EW, et al. The role of histopathological characteristics in distinguishing amalgam-associated oral lichenoid reactions and oral lichen planus. *J Oral Pathol Med*. 2006;35:233-40.
 15. Al-Hashimi I, Schifter M, Lockhart PB, Wray D, Brennan M, Migliorati CA, et al. Oral lichen planus and oral lichenoid lesions: diagnostic and therapeutic considerations. *Oral Surg Oral Med Oral Pathol Oral Radiol Endod*. 2007;103 Suppl:S25. e1-12.
 16. Sousa FA, Rosa LE. Oral lichen planus: clinical and histopathological considerations. *Braz J Otorhinolaryngol*. 2008;74:284-92.
 17. van der Waal I. Oral lichen planus and oral lichenoid lesions; a critical appraisal with emphasis on the diagnostic aspects. *Med Oral Patol Oral Cir Bucal*. 2009;14:E310-4.
 18. Karatsaidis A, Schreurs O, Helgeland K, Axéll T, Schenck K. Erythematous and reticular forms of oral lichen planus and oral lichenoid reactions differ in pathological features related to disease activity. *J Oral Pathol Med*. 2003;32:275-81.
 19. Fernández-González F, Vázquez-Álvarez R, Reboiras-López D, Gándara-Vila P, García-García A, Gándara-Rey JM. Histopathological findings in oral lichen planus and their correlation with the clinical manifestations. *Med Oral Patol Oral Cir Bucal*. 2011;16:E641-6.
 20. Kaplan I, Ventura-Sharabi Y, Gal G, Calderon S, Anavi Y. The dynamics of oral lichen planus: a retrospective clinicopathological study. *Head Neck Pathol*. 2012;6:178-83.
 21. García-García V, Bascones-Martínez A, Martinelli-Klây CP, Álvarez-Fernández, Lombardi T, Küffer R. New perspectives on the dynamics behavior of oral lichen planus. *Eur J Dermatol*. 2012;22:172-7.
 22. Bagan J, Sarrion G, Jimenez Y. Oral cancer: clinical features. *Oral Oncol*. 2010;46:414-7.
 23. Ho MW, Risk JM, Woolgar JA, Field EA, Field JK, Steele JC, et al. The clinical determinants of malignant transformation in oral epithelial dysplasia. *Oral Oncol*. 2012;48:969-76.
 24. Warnakulasuriya S, Reibel J, Bouquot J, Dabelsteen E. Oral epithelial dysplasia systems: predictive value, utility, weaknesses and scope for improvement. *J Oral Pathol Med*. 2008;37:127-33.
 25. Krutchkoff DJ, Eisenberg E. Lichenoid dysplasia: a distinct histopathologic entity. *Oral Surg Oral Med Oral Pathol*. 1985;60:308-15.
 26. Öhman J, Magnusson B, Telemo E, Jontell M, Hasséus B. Langerhans cells and T cells sense cell dysplasia in oral leukoplakias and oral squamous cell carcinomas-evidence for immunosurveillance. *Scand J Immunol*. 2012;76:39-48.
 27. Öhman J, Mowjood R, Larsson L, Kovacs A, Magnusson B, Kjeller G, et al. Presence of CD3-positive T-cells in oral premalignant leukoplakia indicates prevention of cancer transformation. *Anticancer Res*. 2015;35:311-8.
 28. Lopez MA, Feio P, Santos-Silva AR, Vargas PA. Proliferative verrucous leukoplakia may initially mimic lichenoid reactions. *World J Clin Cases*. 2015;16:861-3.
 29. Chainani-Wu N, Purnell DM, Silverman S Jr. Oral leukoplakia development in patients with pre-existing oral lichen planus. *J Calif Dent Assoc*. 2015;43:35-9.
 30. García-Pola MJ, Llorente-Pendás S, González-García M, García-Martin JM. The development of proliferative verrucous leukoplakia in oral lichen planus. A preliminary study. *Med Oral Patol Oral Cir Bucal*. 2016;21:328-34.

Acknowledgment

This research was supported by a grant from Carlos III Health Institute (FIS_PI13/01211) and a Grant from Basque Government (IT809-13).

Conflict of Interest

The authors have declared that no conflict of interest exist.